AIS PennHIP
(877) 727-6800 www.antechimagingservices.com

Owner's Copy

PennHIP Report

Referring Veterinarian: Dr Petra Tavano	Clinic Name: Willow Creek Veterinary Clinic Folsom
Email: petratavanodvm@gmail.com	Clinic Address: 120 Blue Ravine Road Suite 4 Folsom, CA 95630
	Phone:
	Fax:

Patient Information

Client: Hutchings, Frankie	Tattoo Num:
Patient Name: Quartz (Hank)	Patient ID: 1834-19
Reg. Name:	Registration Num:
PennHIP Num: 228397	Microchip Num: 900263004519491
Species: Canine	Breed: GOLDENDOODLE CROSS
Date of Birth: 29 Sep 2025	Age: 20 weeks
Sex: Male	Weight: 25.6
Date of Study: 20 Feb 2026	Date Submitted: 24 Feb 2026
Date of Report: 26 Feb 2026	

Findings

Distraction Index (DI): Right DI = 0.32, Left DI = 0.33.

Osteoarthritis (OA): **No radiographic evidence of OA for either hip.**

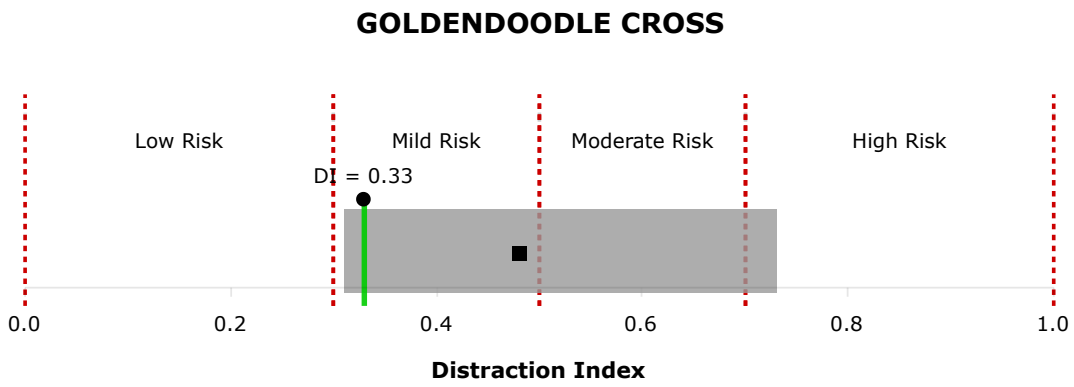
Cavitation/Other Findings: No cavitation present.

Interpretation

Distraction Index (DI): The laxity ranking is based on the hip with the greater laxity (larger DI). In this case the DI used is 0.33.

OA Risk Category: The DI is between 0.31 and 0.49. This patient is at mild risk for hip OA.

Distraction Index Chart:



BREED STATISTICS: This interpretation is based on a cross-section of 4118 canine patients of the GOLDENDOODLE CROSS breed in the AIS PennHIP database. The gray strip represents the central 90% range of DIs (0.31 - 0.73) for the breed. The breed average DI is 0.48 (solid square). The patient DI is the solid circle (0.33).

SUMMARY: The degree of laxity (DI = 0.33) falls within the central 90% range of DIs for the breed. This amount of hip laxity places the hip at a mild risk to develop hip OA. **No radiographic evidence of OA for either hip.**